Case Report

Adenomatoid Odontogenic Tumor involving Maxillary Sinus -A Rare Case Report

Rahul Sharma, Pushpchander Swami¹, Navneet Singh², SM Manjunath³, Lokender Singh², Amandeep Singh⁴, Gagandeep Kaur⁵

Department of Oral Surgery, Adesh Dental College, Bathinda, ¹Maharaja Ganga Singh Dental College and Research Center, Sri Ganga Nagar, Department of Oral Pathology, ²Maharaja Ganga Singh Dental College and Research Center, Sri Ganga Nagar, ³MM College of Dental Sciences and Research, Mullana, Ambala, ⁴BJS Dental College, Ludhiana, ⁵Department of Oral Pathology, Darshan Dental College and Hospital, Udaipur, Rajasthan, India

Corresponding author:

Dr. Rahul Sharma
Department of Oral Surgery,
Adesh Dental College,
Bathinda, Punjab
India.

E mail: rahulsharma1@gmail.com

Received: 12-09-2013

Revised: 22-09-2013

Accepted: 27-09- 2013

Abstract: The Adenomatoid Odontogenic Tumor is a rare, slow growing, benign, odontogenic epithelial tumor with characteristic clinical and histological features; which usually arise in the second or third decade. It is a tumor composed of odontogenic epithelium in a variety of histoarchitectural patterns which are embedded in a mature connective tissue stroma. This case report describes a case of 26 year old female with swelling and occasional mild pain in the upper right canine region. Intraoral examination showed that the labial vestibule was obliterated by expansion of the buccal cortical plate from the upper right lateral incisor to the first molar region. The maxillary right lateral incisor was displaced labially, deciduous canine was retained and permanent canine was missing.

Key words: Adenomatoid Odontogenic Tumor, Histoarchitectural, Obliterated, Retained.

This article may be cited as: Sharma R, Swami P, Singh N, Manjunath SM, Singh L, Singh A, Kaur G. Adenomatoid Odontogenic Tumor involving Maxillary Sinus -A Rare Case Report. J Adv Med Dent Scie 2013;1(2):158-161.

Introduction

Adenomatoid odontogenic tumor was first described by Dreibladt, in 1907, as a pseudo adenoameloblastoma. In 1948 Stafne considered it a distinct entity, but it was classified by others as a variant of ameloblastoma.1 Philipsen and proposed name adenomatoid the odontogenic tumour in 1969 and suggested that it not be regarded as a variant of

ameloblastoma because of its different behavior. This term was adopted by the World Health Organization (WHO) classification in 1971. The However, in 2005 the histologic typing of WHO defined AOT as a tumor composed of odontogenic epithelium presenting variety a histoarchitectural paterns, embedded in mature connective tissue stroma, and characterized by slow but progressive growth.³

The Adenomatoid Odontogenic Tumor (AOT) has been described as an uncommon benign odontogenic tumor with a relative frequency of 2.2 - 7.1%. It is a rare slow growing, benign, odontogenic epithelial tumor with characteristic clinical and histological features which usually arise in the second or third decade. Most AOT occur intraosseously. They surround the crowns and are attached to the necks of unerupted

Case Report

A 26-year-old female presented to the Department of Oral and Maxillofacial Surgery, with swelling and occasional mild pain in the upper right canine region. Intraoral examination showed that the labial vestibule was obliterated by expansion of the buccal cortical plate from the upper right lateral incisor to the first molar region. The maxillary right lateral incisor was displaced labially, deciduous canine was retained and permanent canine was missing (Figure 1).

A

NE

D

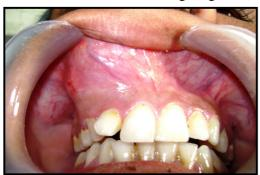

Figure 1: Intraoral examination showing the lesion.

Panoramic radiograph revealed a large, well-circumscribed radiolucency extending throughout the anterior maxilla from the right lateral incisor to the right first molar region involving maxillary sinus with impacted canine (Figure 2). The lesion produced an expansion of tissue and

teeth in a true follicular relationship. Some however have no association with unerupted teeth and a few arise on the gingiva in an extraosseous location.⁵ The tumor affects females more than males in almost a two to one ratio. The maxilla is involved nearly twice as frequently as the mandible of which the canine region is the most commonly involved region.^{6,7} We, hereby report a case of AOT arising from maxillary canine region.

extended into the alveolar processes, disrupting the usual orientation of the anterior teeth and first premolar tooth.

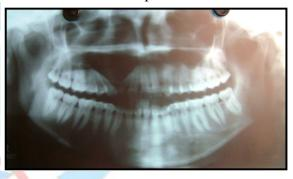

Figure 2: Panoramic radiograph revealed a large, well-circumscribed radiolucency.

On palpation the swelling was soft in consistency without any discharge of fluid. Following this the patient was subjected for FNAC which yielded with straw colored fluid but after aspiration lesion reduced its softness. On the basis of the clinical and radiographic findings, the differential diagnosis was dentigerous cvst. adenomatoid odontogenic tumour, calcifying odontogenic cyst and calcifying epithelial odontogenic tumour. The patient underwent surgery with local anesthesia. A crevicular incison was given; mucoperiosteal flap from the right molar region was reflected to expose the labial aspect of the tumour. The labial cortex was very thin and had several areas of complete resorption (Figure 3).

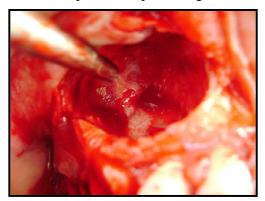

Figure 3: Surgical procedure to remove the lesion.

The tumor was removed and it was tennis ball like rounded lesion (Figure 4).

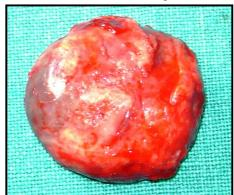

Figure 4: Gross appearance of tumor appearing like a tennis ball.

The areas between the roots of the involved teeth were curetted well. Impacted canine was not involved in lesion; it was away from lesion and was removed after removal of tumor. The cavity was packed with iodine gauze and the flap was sutured in place. Patient was recalled after one week. Histopathological examination revealed sheets of polygonal and spindle shaped cells proliferating in multiple duct like patterns throughout the fibrous connective tissue stroma. The ductal lumina were filled in some areas with eosinophilic material,

although some lumens were empty. The duct like structure exhibits a central space, which is bordered on the periphery by single layer of columnar cells resembling ameloblasts. It was diagnosed as Adenomatoid odontogenic tumor (Figure 5).

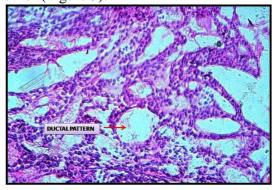

Figure 5: Histological appearance showing duct like pattern.

Healing was uneventful, and there was no evidence of recurrence 1 year after the surgery.

Discussion

NE

D

S

The AOT is an uncommon cause of jaw swelling.⁸ There is a slightly female over male incidence, an almost 2:1,9 and appears most often in the second and third decade of life.⁵ The sex and the age of the patient we described in this report was consisted with the literature. The lesions are typically asymptomatic, but may cause cortical expansion and displacement of the adjacent teeth, as in the case reported here. AOT involves both the bone and soft tissue in configuration. 10,11 anatomic Our followed the biological trend of the common intraosseous location in the maxillary canine region. Cases have been reported in the mandible, molar areas, in maxillary sinus and along with embedded primary teeth.¹² The origin of the AOT is controversial. Because of its predilection for tooth-bearing bone, it is thought to arise from odontogenic epithelium. ^{13,14} The histological typing of the WHO defined the AOT as a tumor of

odontogenic epithelium with duct like structures¹⁵ as in our case and with varying degrees of inductive changes in the connective tissue. The tumor may be partly cystic, and in some cases the solid lesion may be present only as masses in the wall of a large cyst. Moreover, eosinophilic, uncalcified, amorphous material can be found and is called "tumor droplets". Some tumor droplets show a homogenous matrix whereas most tumor droplets reveal electron-dense plaques, 16 most probably represent some form of enamel matrix.¹⁷ Conservative surgical enucleation is the treatment modality of choice. Recurrence of AOT is exceptionally rare, the prognosis is excellent when completely removed in toto.¹⁶

Conclusion

Careful diagnosis and adequate interpretation of clinical and radiographic findings are helpful in arriving at correct diagnosis. But usually the final diagnosis is arrived by histological examination of excised tissue specimen as in our case.

References

- 1.Batra P, Prasad S, Prakash H. Adenomatoid Odontogenic Tumour: Review and Case Report. Pratique Clinique. J Can Dent Assoc 2005; 71(4):250–3.
- 2.Garg D, Palaskar S, Shetty VP, Bhushan A. Adenomatoid Odontogenic Tumour-hamartoma or true neoplasm: a case report. J Oral Scie 2009; 51:155-59.
- 3. Philipsen HP, Reichart PA. Adenomatoid odontogenic tumor. In: Pathology and genetics of head and neck tumors, Barnes L, Everson JW, Reichart P, Sidransky D eds. 2005. IARC Press, Lyon, 304-5.
- 4.Philipsen HP, Reichart PA. Adenomatoid odontogenic tumor: facts and figures. Oral Oncol 1998; 35:125-31.

- 5.Mishra SS, Degwekar SS, Motwani MB, Anand RM. Adenomatoid odontogenic tumor with impacted mandibular canine: a case report. J Clin Exp Dent 2011; 3:373-6
- 6.Sato D, Matsuzaka K, Yama M, Kakizawa T, Inoue T. Adenomatoid odontogenic tumor arising from the mandibular molar region: a case report and review of literature. Bull Tokyo dent Coll 2004; 45: 223-7.
- 7.Dayi E, Gurbuz G, Bilge OM, Ciftcioglu MA. Adenomatoid odontogenic tumour (adenoameloblastoma). Case report and review of literature. Aust Dent J 1997; 42: 315-8.
- 8. Yilmaz N, Acikgozb A, Celebia N, Zenginb AZ, Gunhan O. Extrafollicular Adenomatoid Odontogenic Tumor of the Mandible: Report of a Case. Eur J Dent 2009; 3:71-4.

A

M

D

S

R

- 9. Ajagbe HA, Daramola JO, Junaid TA, Ajagbe AO. Adenomatoid odontogenic tumor in a black African population: report of thirteen cases. J Oral Maxillofac Surg 1985; 43:683-687.
- 10. Tsaknis PJ, Carpenter WM, Shade NL. Odontogenic adenomatoid tumor: Report of case and review of the literature. J Oral Surg 1977;33:146-9.
- 11. Bedrick AE, Solomon MP, Ferber I. The adenomatoid odontogenic tumor: An unusual clinical presentation. Oral Surg Oral Med Oral Pathol 1979; 48:143-5.
- 12. Mutalik VS, Shreshtha A, Mutalik SS, Radhakrishnan. Adenomatoid odontogenic tumour: A unique report with histological diversity. J Oral Maxillofac Pathol 2012;16(1):118-21.
- 13. Giansanti JS, Someren A, Waldron CA. Odontogenic adenomatoid tumor (adenoameloblastoma), Survey of 3 cases. Oral Surg Oral Med Oral Pathol 1970; 30:69-88.

- 14. Tajima Y, Sakamoto E, Yamamoto Y. Odontogenic cyst giving rise to an adenomatoid odontogenic tumor: report of a case with peculiar features. J Oral Maxillofac Surg 1992;50:190-193.
- JG, Depprich 15. Handschel RA. Zimmermann AC, Braunstein S, Kübler NR. Adenomatoid odontogenic tumor of the mandible: review of the literature and report of a rare case. Head Face Med 2005;24:1-3.
- 16. Katpar, Mehwash Kashif, Naghma Azad, Navid Rashid Qureshi. Maxillary Adenomatoid Odontogenic Tumour - An Uncommon Oral Pathology, Reported Locally. Journal of Liaquat Univ Med Health Scie 2010;9(3):155-8.
- 17. Philipsen HP, Reichart P A. Adenomatoid odontogenic tumour: facts and figures. Oral Oncol 1999;35(2):125-31.

Source of support: Nil

Conflict of interest: None declared

Acknowledgment: Authors would like to thank the patient for providing consent to use her M

> D S R

photographs in this article.