Case Report

Central Odontogenic Fibroma (WHO type) mimicking Fibro-osseous **Lesion- A Case Report**

Tajinder Kaur Saggu¹, Shams Ul Nisa², Ramandeep Singh Brar³, Saloni Sharma¹

Departments of ¹Oral & Maxillofacial Pathology, ³Oral & Maxillofacial Surgery Dasmesh Institute of Research & Dental Sciences, Faridkot- 151203, Punjab, India. ²Oral Medicine and Radiology, Bharati Vidyapeeth Deemed University Dental College and Hospital Pune, Maharashtra, India

	Abstract:			
	The odontogenic fibroma is a relatively rare, slow-			
Corresponding Author:	growing, benign odontogenic neoplasm of the jaws,			
Dr. Tajinder Kaur Saggu	with the potential to recur after excision. The World Health Organization (WHO) classified odontogenic			
Department of Oral & Maxillofacial				
Pathology,	(Epithelial-rich) 2) simple type (epithelial-poor type). It commonly occurs during middle age and has			
Dasmesh Institute of Research &	predilection for mandible. This article presents a rare			
Dental Sciences,	case of Central Odontogenic Fibroma (WHO type) in a 24-year-old female demonstrated radiographically as			
Faridkot- 151203, Punjab, India	mixed lesion involving right maxillary premolar -			
E-mail: dr.tajinder_08@yahoo.com	molar region. OF can mimick fibro-ossoeus lesions so, we recommend that vigilant comprehensive analysis			
Received: 22-07-2014	of all the pertaining clinical, radiographic and histopathological aspects should be carried out with			
Revised: 22-08-2014	long term follow up after required treatment. Key words: Odontogenic fibroma, Intra-osseous, benign.			
Accepted: 26-08-2014				

This article may be cited as: Saggu TK, Ul Nisa S, Brar RS, Sharma S. Central Odontogenic Fibroma (WHO type) mimicking Fibro-osseous Lesion- A Case Report. J Adv Med Dent Scie Res 2014;2(3):165-170.

ntroduction: Odontogenic fibromas (OFs) were defined in the latest classification of the World Health Organization (WHO) as a uncommon neoplasm characterized by an erratic quantity of inactive odontogenic epithelium in a rather-mature fibrous stroma.^[1] OF is considered to be an "Elusive and controversial tumor" due to its rarity and the uncertainty.^[2] It is a benign neoplasm, representing 1% to 2.5% of swelling of jaw.^[2] COF radiographically oral biopsy specimens.^[3] It occurs either as a presents as uni- or multilocular radiolucencies

central (intra-osseous) lesion (COF) or as peripheral lesion (POF).^[3] POF is more common than it counterpart by ratio of 1.4:1.^[2] The age group for the occurrence of OF varies from 4 to 80 years, with an average of 40 years. It may affect both genders, but has slight female predilection.^[1] It has predilection to occur in the mandible and is generally asymptomatic except for the

Journal of Advanced Medical and Dental Sciences Research [Vol. 2]Issue 3] July-September 2014 165 with well-defined borders. In some rare cases, it might present mixed radiolucent and radiopaque features and undefined borders.^[4] Root resorption is common and lesion located between teeth often cause root divergence.^[5] Microscopically, it is characterized by proliferation of cellular fibrous or fibromyxomatous connective tissue that exhibits variable amounts of odontogenic epithelium, mostly designated as epithelium-poor or epithelium-rich subtype. Foci of calcification in the form of dentinoid, cementicles, or bone may also be seen.^[3]

Here we presents a rare case of Central Odontogenic Fibroma (WHO type) in a 24-year-old female involving right posterior region of maxilla i.e premolar – molar region with emphasis on its differential diagnosis.

Case Report:

A 23 -year-old, female patient reported with a chief complaint of swelling in the upper right back tooth region of the jaw, since 4 months and also complains of pain in the same region since 1 month. Swelling was initially small in size and gradually increased to the present size. After 3 months patient developed pain, which was sudden in onset, mild, dull, intermittent in nature and nonradiating type. The patient's medical history was non-contributory.

Extra-oral examination revealed, a solitary diffuse swelling present on right side of the face extending superior- inferiorly from infra-orbital margin to the line joining corner of mouth to tragus of ear, medio-laterally from ala of nose to the 3cm away from tragus of ear. It measures approximately 3x3cm in diameter, oval in shape, smooth surface with normal color as that of adjacent skin. (Figure 1a). The swelling was firm in consistency and non tender on palpation. On intraoral examination, a solitary, well defined swelling was evident in right maxillary vestibule extending from distal aspect of 13 and to mesial aspect of 16. The swelling was oval in

shape, measuring 3x2cm in size, having smooth and shiny surface with normal overlying mucosa causing obliteration of buccal vestibule (Figure 1b). On the palatal aspect, intact swelling measuring 4 x 2cm was also seen on right side extends anterioposteriorly from mesial aspect of 13 to the distal aspect of 18 and medio-laterally from attached gingiva of 13 to 17 region 1cm away towards mid palatal suture (Figure 1c). On palpation, swelling was firm, non tender and compressible in nature with grade II mobility of 14, 15 and 16. Provisional diagnosis of Fibrous Dysplasia was given. The panoramic radiograph revealed a welldefined, unilocular, mixed radiopaque radiolucent area with a ground glass appearance. Obliteration of right maxillary sinus was seen along with divergence of roots in relation to 14, 15 and 16 (Figure 2b). Correlating history, clinical examination and radiographic findings, a differential diagnosis of Fibrous dysplasia, Focal Cemento-osseous dysplasia and Ossifying fibroma was made. Incisional biopsy was done and the sample was sent for histopathological examination. The gross specimen consisted of a piece of tissue which was 2x1 cm in size, reddish brown in color and soft in consistency. The histological findings showed thin strands and small islands of odontogenic epithelium scattered within cellular, fibrous connective tissue stroma containing plump fibroblasts interspersed with bundles of collagen fibers. The stroma was vascular with few multinucleated giant cells and foci of calcification in it (Figure 3). Based on the clinical, radiographic and histologic findings, a diagnosis of central odontogenic fibroma was made and categorized as epithelium-rich or WHO type. Based on this diagnosis surgery was performed and tumor was enucleated followed by curettage and patient uneventful revealed recovery. Then prosthetic rehabilitation was initiated

Journal of Advanced Medical and Dental Sciences Research [Vol. 2]Issue 3] July-September 2014

Saggu TK et al. Central Odontogenic Fibroma (WHO type).

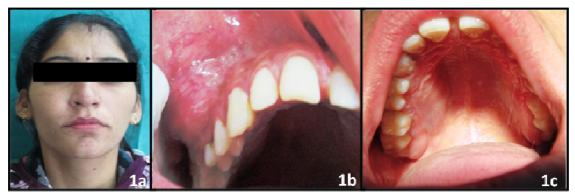

Figure 1: a) Extra-oral solitary diffuse swelling present on right side of the face; b) Swelling in relation to distal aspect of 13 to 16 causing obliteration of right maxillary buccal vestibule; c) Palatal swelling involving attached gingiva of 13 to 17 regions.

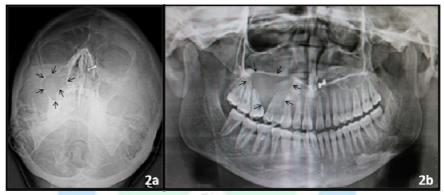

Figure 2: a) PNS view with obliteration of right maxillary sinus with areas of radiopaque structures in the centre of the lesion; b) Mixed radiolucency with divergence of roots in relation to 14, 15 and 16 with a ground glass appearance.

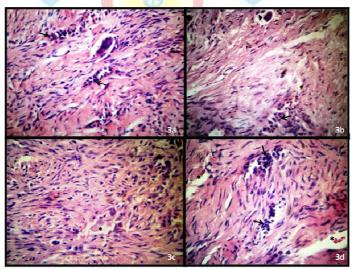

Figure 3: a) Photomicrograph showing numerous islands and strands of odontogenic epithelium (arrow); b) Few multinucleated giant cells (arrow head); c) & d) Foci of calcifications (asterias) within cellular fibrous stroma. (H&E, 40x).

Journal of Advanced Medical and Dental Sciences Research |Vol. 2|Issue 3| July-September 2014 167

Saggu TK et al. Central Odontogenic Fibroma (WHO type).

Features	Central odontogenic fibroma	Fibrous dysplasia	Cemento-osseous dysplasia (COD)	Cemento-ossifying fibroma/ Ossifying fibroma
Etiology	Benign neoplasm of mesenchymal	Somatic mutation in the GNAS1 gene	Derived from elements within the periodontal ligament space	True benign neoplasm of bone
Clinical findings	Age: b/w 4-80 years (Mean- 40 years)	Age: 2 nd - 3 rd decades	Age: 3 rd - 5 th decades	Conventional OF: 3 rd - 4 th Juvenile OF: Aggressive: < 15 years Psammomatoid: (5- 15 yrs) Trabecular: (8.5-12 yrs)
	Female predilection	Female	Female predilection	Female predilection
			Periapical COD (PA- COD)- Anterior mandible Focal COD(Fo-COD) and Florid COD (Fl COD Posterior mandible	Affects mandibular posterior region.
	Slow growing, painless swelling causing cortical expansion			Slow-growth, no association with root apices, may cause roots displacement.
Radiologic findings	multilocular radiolucencies with well-defined borders. About 10% to 15% of tumors	Poorly defined radiolucency in early stage and acquires more radiopacities with maturity. Typically shows orange peel or ground glass appearance.	cy, with time may exhibit radiopacity Fo-COD : irregular radiol- ucency/mixed radiographic appearance with well-defined borders. Fl-COD : numerous, irreg-	sharply defined smooth,
Histology	shaped fibroblasts. Foci of odontogenic epithelial rests, small, round calcifications WHO type : A more cellular and collagenous stroma that contains cords and islands of odontogenic epithelium. Acellular, round or ovoid, cementum-like or droplet- like calcifications.	cytologically uniform fibrous stroma with delicate and irregularly shaped trabeculae of woven bone resembling Chinese character & lack osteoblastic rimming. Pattern of mineralization is uniform throughout the lesion.	Replacement of bone with cellular fibroblastic tissue within which there is deposition of bony trabeculae and/ or rounded cementum like masses. Lack encapsulation, lesional tissue blends with adjacent bone Haemorrhage is uniformly present throughout the tissue	Unenc-apsulated lesion having cell-rich fibrous stroma. Psammomatoid type - rounded acellular psammoma like bodies having basophilic centres with peripheral eosinophilic osteoid rim. Trabecular type- delicate, anatomosing bony trabeculae rimmed by osteoblasts, less prominent vascularity, haemo- rrhage at periphery of lesion.
Treatment	Curettage.		required for COD.	Complete surgical removal.

Table 1: Differential diagnosis: Odondogenic fibroma and similar fibrous jaw lesions

Journal of Advanced Medical and Dental Sciences Research |Vol. 2|Issue 3| July-September 2014

168

to restore function and esthetics. Patient was followed up for 15 months without any report of recurrence.

Discussion: Central odontogenic fibroma (COF) has been described as an unusual, slow-growing tumor of the jaw. It appears as an asymptomatic extension of the cortical plate of the mandible or maxilla.^[4] Unlike ameloblastoma, it is not locally invasive.^[3] Shafer et al considered odontogenic fibroma neoplasm with а distinct its own clinical histopathologic and features separating it from other odontogenic tumors. ^[2]COFs usually occur in adults and shows a female predilection (M:F= 1:2.8). ^[6] The sex and the age of the patient we described in this paper are consistent with the literature. The most common site for the presentation of mandibular posterior **COFs** is the (premolar/molar) region, while in the maxilla they are mostly observed in the anterior region^[1] unlike in our case where the lesion M occurs much less commonly than the simple was present in maxillary posterior region and which was rare according to its site.

Usually, COF exhibits slow growing painless swelling that results in cortical expansion. Clinical symptoms such as pain and paresthesia are uncommon^[7] but in our case, patient presented with gradually increasing asymptomatic swelling which eventually became painful. In some cases, it presents as slowly enlarging hard swelling which is sometimes recognized by presence of slow growing diastema due to dislocation of adjacent teeth. The affected patients may have tooth mobility or displacement.^[8] In present case, the bony hard swelling was associated with mobility of involved teeth (14, 15, 16).

Radiological examination showed that the odontogenic fibroma is an eminently unilocular radiolucency with well-defined margins and large size lesions tend to have multilocular appearance with poorly defined or diffused borders in rare case.^[7] In few

cases, radiopacity can be seen within a radiolucent area, as in our case, the lesion showed mixed radiopaque- radiolucent areas with glass ground appearance.^[9] The great overlap in radiologic variation and appearance of the COFs with other lesions means it should be carefully differentiated from similar fibrous lesions.(Table 1)^[2,5,10,11]. Histologically, the CODF is categorized into two types: the epithelium-rich type (WHOtype) and the epithelium poor type (Simple type). The epithelium rich type shows more epithelial islands or strands distributed in fibrous tissue. It contains mineralized material that has been interpreted as osteoid, cementum-like or dysplastic dentin. The epithelium poor type lesions are less cellular and the epithelial tissue is not necessarily presented. It is generally believed that odontogenic epithelium is not always presented in the COF and the WHO type D type.^[8,12] In our case, thin strands and islands 5 of odontogenic epithelium were seen scattered within cellular fibrous stroma. Foci of calcification and few multinucleated giant cells were seen along with odontogenic epithelium. Thus the diagnosis of central odontogenic fibroma i.e epithelium-rich or WHO type was made.

Different treatment recommendations were suggested in the literature for CODF. Recurrences have been reported, but are very uncommon. One piece enucleation of the lesion is possible because it has no attachment to a tooth root and bone but, a few cases, which have grown large, may necessitate tooth extraction to have more access for total removal.^[6] In our case, enucleation followed by curettage was done and the lesion was removed. Extraction of 15 and 16 was done followed by prosthetic rehabilitation restore function to and esthetics. The present case showed no sign of recurrence after 15 months of follow-up.

Journal of Advanced Medical and Dental Sciences Research [Vol. 2]Issue 3] July-September 2014

Saggu TK et al. Central Odontogenic Fibroma (WHO type).

We retrieved pubmed and medline literature accessed on April 3, 2014 and we obtained 20 cases of central odontogenic fibroma-WHO type.

Conclusion: It is imperative that all fibrous lesions of the jaws should also be taken into account to arrive at final diagnosis. Keeping in mind that OF can mimick fibro-ossoeus lesions so, we recommend that vigilant comprehensive analysis of all the pertaining clinical, radiographic and histopathological aspects should be carried out. We also emphasize on the fact OF have tendency for recurrence so it should be followed up for long term to detect any signs of recurrence.

References:

- 1. Niklander S, Martinez R, Deichler J, Esguep A. J Dent Sci 2011; 6: 123-127.
- 2. Shafer WG, Hine MK, Levy BM. Shafer's textbook of oral pathology. 6th Elsevier: 2009. M
- 3. Armas JM, Hunter KD, Jenkins MM. unusual < Odontogenic fibroma: An presentation. J Oral Maxillofac Pathol 12. Chuang HP and Tsai LL. Central 2008; 12:68-71.
- 4. Daskala I, Kalyvas D, Kolokoudias M, Vlachodimitropoulos D, Alexandridis C. Central odontogenic fibroma of the mandible: a case report: J Oral Scie 2009;51(3): 457-461.
- 5. Neville, Damm, Allen, Bouquet, oral and maxillofacial pathology, 3rd ed. Elsevier.

- 6. Brazão-Silva MT. Fernandes AV. Durighetto-Júnior AF, Cardoso SV, Loyola AM Central odontogenic fibroma: a case report with long-term follow-up. Head & Face Medicine 2010, 6:20.
- 7. Kyung-Soo Nah. Central odontogenic fibroma, a case report. Imaging Scie Dent 2011; 41: 85-8.
- 8. Talukder S, Agarwal R, Gupta P, BS Santosh, Misra D. Central Odontogenic fibroma(WHO type): A case report and review of literature. J Indian acad oral med radiol 2011; 23(3): 259-262.
- 9. Sato FRL, de Moraes M; Central Odontogenic Fibroma: Description of a Case and Review, Int J Oral-Med Sci 2008;7(1):50-53.
- 10. Hall G. Fibro-osseous lesions of the head and neck. Diagnostic Histopathol 2012; 18(4):149-158.
- ed. 11. Faizan Alawi. Benign Fibro-osseous Diseases of the Maxillofacial Bones A Review and Differential Diagnosis. Am J Clin Pathol 2002;118(Suppl 1):S50-S70.
 - Odontogenic Fibroma of Mandible A Case Report: Taiwan J Oral Maxillofac Surg September 2008;19: 179-185.
 - 13. Hwang E, Lee S. Central odontogenic fibroma of the simple type. Korean J Oral Maxillofac Radiol 2002; 32:227-30.
 - 14. Kinney L, Bradford J, Cohen M, Glickman R. The Aggressive Odontogenic Fibroma: Report of a Case. J Oral Maxillofac Surg 1993; 51:321-4.

Corresponding Author: Dr. Tajinder Kaur Senior Lecturer, Department of Oral & Maxillofacial Pathology, Dasmesh Institute of Research & Dental Sciences, Faridkot-151203, Punjab, India

Source of support: Nil

Conflict of interest: None declared