## Journal of Advanced Medical and Dental Sciences Research

@Society of Scientific Research and Studies

Journal home page: <u>www.jamdsr.com</u> doi: 10.21276/jamdsr UGC approved journal no. 63854

(e) ISSN Online: 2321-9599; (p) ISSN Print: 2348-6805 SJIF (Impact factor) 2017= 6.261; Index Copernicus value 2016 = 76.77

# Review Article

## Management of Temporomandibular Disorders- A Brief Review Part II

Sehajneet Kaur<sup>1</sup>, Ruhani Singh<sup>2</sup>

<sup>1,2</sup>BDS (Intern), Sri Guru Ram Das Institute of Dental sciences & Research, Amritsar, Punjab.

#### *ABSTRACT*

Temporomandibular Disorders (TMDs) are one of the most common disorders in the maxillofacial region which usually present with jaw pain or dysfunction, earache, headache, discomfort in chewing and locking of jaw. Early diagnosis is important because it is proven that acute TMDs respond well to treatment in contrast to chronic TMDs. Most patients improve with a combination of noninvasive therapies, including patient education, pharmacotherapy, physical therapy, and occlusal devices. Noninvasive or conservative therapy should be attempted before pursuing invasive or permanent therapy. The aim of this article is to review the methods of management of TMDs and their outcomes.

Key words: Temporomandibular disorder, Pain and dysfunction.

Received: 11 August 2018 Revised: 22 September 2018 Accepted: 23 September 2018

**Corresponding author:** Dr Sehajneet Kaur, BDS (Intern), Sri Guru Ram Das Institute of Dental sciences & Research, Amritsar, Punjab, India

This article may be cited as: Kaur S, Singh R. Management of Temporomandibular Disorders- A brief review Part II. J Adv Med Dent Scie Res 2018;6(10):82-86.

### INTRODUCTION

group of musculoskeletal and neuromuscular conditions involving the temporomandibular joint complex, and surrounding musculature and osseous component. TMDs affect up to 15% of adults, with peak incidence at 20 to 40 years of age. Common symptoms include jaw pain or dysfunction, earache, headache, and facial pain. The etiology of TMD is multifactorial and includes biologic, environmental, social, emotional, and cognitive triggers. Only 5% to 10% of patients require treatment for TMDs, and 40% of patients have spontaneous resolution of symptoms. In a long-term follow up study, 50% to 90% of patients had pain relief after conservative therapy. A multidisciplinary approach is successful for management of TMDs. Initial treatment goals should focus on resolving pain and dysfunction. Surgical interventions were reserved

Temporomandibular disorder (TMD) are a heterogeneous

for patients whose symptoms did not improve after a trial of conservative therapy.

#### **TREATMENT**

The treatment of temporomandibular disorders can be divided into 3 broad categories: noninvasive, minimally invasive, and invasive management. The specific management plan can vary depending on the specific diagnosis and severity of TMD.

#### **Goals of treatment**

- 1. Decreasing joint pain
- 2. Increasing joint function and opening
- 3. Preventing further joint damage
- 4. Improving overall quality of life and reducing diseaserelated morbidities

## NONINVASIVE TREATMENT OPTIONS

#### Phase 1

History of hypothyroid, Vitamin deficiencies, Hyper uricemia, Mc rdle's disease, Trigger point in muscle, sleep disturbance, emotional stress, dental treatment



MTrp, muscle tenderness, cyclic nature of pain, decreased mouth opening. Hyper irritable spots Deep and achy pain. EMG/EEG
Ultrasonography
MRI to rule out joint disease.

Patient education/assurance/re-assurance/discuss and counseling regarding cause and course of the disease along with local and systematic predisposing factor.<sup>4</sup>

Non Invasive Treatment Options (Physical therapy/ Occlusal therapy/ Drugs)

## **Physical Therapy**

Physical therapy is commonly used in the outpatient setting to relieve musculoskeletal pain, reduce inflammation, and restore oral motor function. Physical therapy plays an adjunctive role in virtually all TMJ disorders treatment regimens. Various physical therapy modalities are available to the outpatient health provider (**Table 1**).<sup>5</sup>

**Table 1:** Description of treatment modalities

Modality	Description
Exercise therapy	Technique include manual therapy, postural exercise, muscle stretching, and strengthening exercise. Passive and active stretching of muscles or range-of-motion exercise are performed to increase oral opening and decrease pain.
Thermal therapy	It involves the superficial application of a dry or moist heat/cold pad directly to the affected area typically in 20-min intervals. it is used in conjunction with exercise therapy in the treatment of inflammation and TMJ hypomobility.
Acupuncture	It is thought to stimulate the production of endorphins, serotonin, and acetylcholine within the central nervous system, or it may relieve pain by acting as a noxious stimulus. Treatment involves the placement of needles in the face and hands and are typically given weekly for a total of 6 weeks.

#### **Occlusal or Stabilization Splints**

The use of occlusal splints is thought to alleviate or prevent degenerative forces placed on the TMJ, articular disk, and dentition. These devices may benefit a select population of patients with severe bruxism and nocturnal clenching. There are varying designs (**Table 2**), all of which function similarly to disengage the condylar head from the fossa and articular disk.<sup>5</sup>

## Pharmacotherapy (Drugs)

Pharmacologic therapy in conjunction with other treatment modalities often play an important role in the management of TMD. The aim of pharmacotherapy can be divided into 2 main goals.<sup>7</sup>

- 1. Treatment of underlying disease process
- 2. Alleviation of disease associated symptoms, such as pain and swelling

There are various classes of medications that function to target each of the 2 treatment goals (Table 3).8

Table 2: Major types of occlusal splints used in TMD therapy

Splint type	Design
Stabilization splint	Hard acrylic with full coverage of maxillary and mandibular dentition in centric occlusion.
Repositioning splint	Hard acrylic with full coverage of maxillary or mandibular dentition with inclines to guide mandible to a more anterior position
Soft splint	Similar to hard stabilization splints but made from a more inexpensive pliable material.

Table 3: Types of medication used in TMD treatment

Class	Example	
NSAIDs	Ibuprofen, naproxen, diclofenac, aspirin, etodolac	
Opioids	Codeine, oxycodone, morphine, hydromorphone, meperidine	
Corticosteroids	Prednisone, dexmethasone, hydrocortisone	
Muscle relaxants	Cyclobenzaprine, carisoprodol, baclofen	
Antidepressants	Amitriptyline, trazodone, fluoxetine, sertraline	
Anxiolytics	Alprazolam, lorazepam, oxazepam, diazepam, buspirone	

#### MINIMALLY INVASIVE TREATMENT OPTIONS

### Phase II

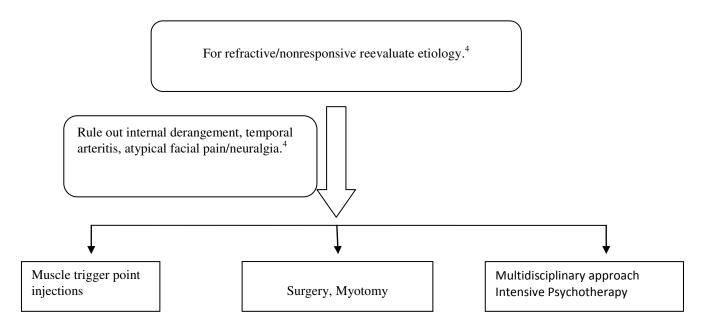

## **Intra-articular Injections**

Intra-articular injections of the TMJ with local anesthetics or corticosteroids can be used for treatment of inflammation within the TMJ capsule. Intra-articular injection should only be used for severe acute exacerbations or after conservative therapies have been unsuccessful. Repeated intra-articular corticosteroid injections are not recommended. Local anesthetics and botulinum toxin (Botox) can also be used in trigger-point injection for treatment of chronic bruxism. Different therapeutic solutions can be injected directly into TMJ space and allow for the targeted treatment of inflammation and joint degeneration. (Table 4)<sup>12</sup>

Table 4: Types of intra-articular injections used in treatment of TMD

Hyaluronic Acid	A natural component of TMJ synovial fluid and lubricates and maintains the normal internal environment of the joints. 13
Corticosteroids	Reduction of inflammatory factors and reducing the activity of the immune system. <sup>5</sup>

## Arthrocentesis/Arthroscopy

Arthrocentesis and arthroscopy are safe and quick minimally invasive procedure that are used in patients who are resistant to more conservative treatment modalities (**Table 5**).

**Table 5:** Arthrocentensis and arthroscopy for TMD treatment

	**
Arthrocentesis	<ul> <li>Procedure involves the insertion of small needles into the joint so that fluid can be irrigated through the joint to remove debris and inflammatory by products.</li> <li>Recently reported 83.5% treatment success rate in patients with internal derangement and osteoarthritis.<sup>14</sup></li> </ul>
Arthroscopy	<ul> <li>Involves insertion of an arthroscope and inspection of the TMJ under fluid distention under general anesthesia, which allows mobilization of the joint under direct visualization. <sup>15</sup></li> <li>More than 90% success rate as defined as improved mobility, pain and function. <sup>16</sup></li> </ul>

#### INVASIVE TREATMENT OPTIONS

#### **Arthroplasty**

Open-join arthroplasty is surgery to repair, reposition, replace, or remove parts in joint. This usually involves the articular discs that cushions the jaw joint. During open-joint arthroplasty of the jaw, an incision is made in the skin to expose the jaw joint. Procedure is done under general anesthesia. Complications are rare but include wound infection, facial nerve injury, permanent occlusal changes, relapsing joint pain, and life-threatening vascular injuries.<sup>17</sup>

#### **Total Joint Replacement**

The need for TMJ replacement typically indicates severely damaged joints with end-stage disease that has failed all other more conservative treatment modalities.<sup>5</sup> The primary function of joint replacement surgery is to relieve pain and restore function, which includes transmitting physiological loads and the provision of both a physiological range of movement and an articulation with minimum friction and wear. It has been demonstrated that the use of appropriate biomaterials and design parameters can decrease material wear and increase longevity of TMJ replacement devices.<sup>18</sup>(**Table 6**)

<b>Table 6:</b> Biomaterials for application in TMJ				
Autogenous costochondral bone grafts	Have been frequently used in TMJ reconstruction in the past because of its gross anatomic similarity to the mandibular condyle, ease of adaption to the recipient site, and its demonstrated growth potential in juveniles. <sup>19</sup>			
Titanium joint design	Currently, various custom and stock titanium joint designs are available, which consist of both a fossa and a condylar component held in place by screw fixation. <sup>5</sup>			

#### Conclusion

Temporomanibular disorders should be treated with multidisciplinary approach as other musculoskeletal complaints. If TMD is left untreated, symptoms can worsen and extend far beyond the jaw and mouth area. Conservative therapy is best as a first-line approach for treating the patient. Appropriate referral to pain management services should be considered rather than clutching at surgical options. Treatment goals in patient with TMD are pain relief and return of function. These goals will be achieved only if TMDs are diagnosed properly and treatment plan is taken with consideration of mental and physical problem with predisposing factors.

#### References

- Robert L. Gauer, Michael J. Semidey. Diagnosis and Treatment of Temporomandibular Disorders. Am Fam Phys 2015; 91(6): 378-386.
- Garefis P, Grigoriadou E, Zarifi A et al. Effectiveness of conservative treatment for craniomandibular disorder: a 2year longitudinal study. J Orofac Pain. 1994; 8(3): 309-314.
- Indresano A, Alpha C. Nonsurgical management of temporomandibular joint disorders. In:Fonseca RJ, Marciani RD, Turvey TA, eds. Oral and Maxillofacial Survey. 2nd ed. St. Louis, Mo.: Saunders/Elsevier; 2009: 881-897.
- Pal U S, k Lakshya, Mehta G, Singh N, Singh G, Singh M, Yadav H K. Trends in management of myofacial pain. Nat J Maxillofac Surg 2014; 5(2): 109-116.
- Liu F, Steinkeler A. Epidemiology, Diagnosis, and Treatment of Temporomandibular Disorders. Dent Clin N Am 2013; 57: 465-479.
- Friction JR. Management of masticatory myofascial pain. Semin Orthod 1995; 1(4):229-43.
- Dionne RA. Pharmacologic treatments for temporomandibular disorders. Oral Surg Oral Med Oral Pathol Oral Radiol Endod 1997; 83(1):134-42.
- Data from List T, Axelsson S, Leijon G. Pharmacologic interventions in the treatment of temporomandibular disorder, atypical facial pain, and burning mouth sundrome. A qualitative systematic review. J Orofac Pain 2003;17(4):301-10.

- Okeson JP, for the American Academy of Orofacial pain. and Management. Chicago, Ill.: Quintessence Pub, 1996.
- American Society of Temporomandibular Joint Surgeons. Guidelines for diagnosis and management of disorder involving the temporomandibular joint and related musculoskeletal structures. Cranio 2003;21:68-76.
- 11. Shankland WE II. Temporomandibular disorders: standard treatment options. Gen Dent 2004; 52: 349-55.
- 12. Li C, Zhang Y,Lv J, et al. Inferior or double joint spaces injection versus superior joint space injection for temporomandibular disorders: a systematic review and meta-analysis. J Oral Maxillofac Surg 2012; 70(1): 37-44.
- Shi Z, Guo C, Awad M. Hyaluronate for temporomandibular joint disorders [review]. Cochrane Database Syst Rev 2003; (1):CD002970.
- Monje-Gil F, Nitzan D, Gonzalez-Garcia R. Temporomandibular joint arthrocentesis. Review of the literature. Med Oral Patol Oral Cir Bucal 2012; 17(4): e575-81
- 15. Indresano AT. Surgical arthoscopy as the preferred treatment for internal derangements of the temporomandibular joint. J Oral Maxillofac Surg 2001; 59(3): 308-12.
- McCain JP, Sanders B, Koslin MG, et al Temporomandibular joint arthroscopy: a 6-year multicenter study of 4,831 joints. J Oral Maxillofac Surg 1996;50(9):926-30.
- 17. Fonseca RJ Oral annd maxillofacial surgery. Chicago: Saunders; 2000. Print.
- 18. N. Fakeh-Gomez, L.M. Gonzalez-Perez, B. Gonzalez Perez-Somarriba. Total Joint Replacement: Biomaterials for application in the Temporomandibular Joint. IFMBE proceeding 41: 77-80.
- 19. MacIntosh RB. The use of autogenous tissue in temporomandibular joint reconstruction. J Oral Maxillofac Surg 2000; 58: 63-9.

Source of support: Nil Conflict of interest: None declared

This work is licensed under CC BY: Creative Commons Attribution 3.0 License.